Case Report pISSN 1738-2637 / eISSN 2288-2928 J Korean Soc Radiol 2016;75(5):410-414 http://dx.doi.org/10.3348/jksr.2016.75.5.410

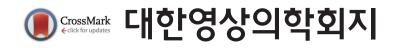

A Case of a Desmoid Tumor with an Ureterotumoral Fistula Detected on Renal Scintigraphy 신장 신티그래피에서 발견된 요관-종양 샛길을 동반한 데스모이드 종양 1예

Hyun Woo Yoo, MD¹, Kyu Taek Lee, MD², Sang Mi Lee, MD^{3*}

Departments of ¹Radiology, ²Internal Medicine, ³Nuclear Medicine, Soonchunhyang University Cheonan Hospital, Cheonan, Korea

Desmoid tumors are rare benign tumors with aggressive fibroblastic proliferation. Although desmoid tumors do not metastasize, they have locally aggressive features and can cause a urinary fistula. Here, we report a case of a 35-year-old woman with Gardner syndrome who was diagnosed with an intra-abdominal desmoid tumor 1 year previously and who presented with a newly developed cystic mass lesion on a computed tomography scan. The cystic mass lesion was clinically diagnosed as an urinoma from the right ureterotumoral fistula; thus, surgical resection of the mass lesion was planned. However, Tc-99m diethylenetriamine pentaacetic acid renal scintigraphy revealed bilateral ureterotumoral fistulas; hence, the treatment plan was changed to conservative management.

Index terms

Desmoid Tumor Radionuclide Imaging Urinary Fistula Diethylenetriamine Pentaacetic Acid Received April 25, 2016 Revised June 3, 2016 Accepted June 22, 2016 *Corresponding author: Sang Mi Lee, MD Department of Nuclear Medicine, Soonchunhyang University Cheonan Hospital, 31 Suncheonhyang 6-gil, Dongnam-gu, Cheonan 31151, Korea. Tel. 82-41-570-3540 Fax. 82-41-572-4655 E-mail: c91300@schmc.ac.kr

This is an Open Access article distributed under the terms of the Creative Commons Attribution Non-Commercial License (http://creativecommons.org/licenses/by-nc/3.0) which permits unrestricted non-commercial use, distribution, and reproduction in any medium, provided the original work is properly cited.

INTRODUCTION

Desmoid tumors are rare tumors and are characterized by aggressive fibroblastic proliferation (1). The risk of developing a desmoid tumor increases more than 800-fold in patients with familial adenomatous polyposis including Gardner syndrome (1). Desmoid tumors are non-malignant and do not metastasize, but they can be fatal through local invasion (1). This tumor has infiltrative features and can result in urinary tract obstruction, and occasionally, an abscess or fistula (1). However, ureteral fistulas caused by desmoid tumors are rarely reported (2-4).

Renal scintigraphy using Tc-99m diethylenetriamine pentaacetic acid (DTPA) has been widely used to evaluate renal function and true obstructive uropathy. Furthermore, some studies have reported the utility of renal DTPA scintigraphy for detecting abnormal formation of the urinary tract (3, 5). We report a case of a patient with Gardner syndrome, in whom renal scintigraphy with Tc-99m DTPA revealed bilateral ureterotumoral fistulas caused by an intra-abdominal desmoid tumor, which changed the treatment plan.

CASE REPORT

A 35-year-old woman with Gardner syndrome presented to our medical center with abrupt onset abdominal pain. She had undergone total colectomy at the age of 29 years, and a mass lesion in the small bowel mesentery detected 1 year previously was histologically confirmed to be a desmoid tumor (Fig. 1). She was subsequently treated with several chemotherapy cycles for the desmoid tumor, but the tumor did not respond. She had undergone a right percutaneous nephrostomy (PCN) during chemotherapy due to hydronephrosis caused by the desmoid tumor. The patient's vital signs were stable on admission. Laboratory results revealed the upper normal limit of the white blood cell (WBC) count $(10.2 \times 10^3/\mu L)$; normal range, $4.0-10.8 \times 10^3/\mu L)$, a low hemoglobin level (9.7 g/dL; normal range, 12.0-16.0 g/dL), a low platelet count $(100.0 \times 10^3/\mu L)$; normal range, $130-400 \times 10^3/\mu L)$, a normal creatinine level (1.2 mg/dL; normal range, 0.5-1.2 mg/dL), and a high C-reactive protein level (69.8 mg/dL). The results of a WBC differential test revealed a high differential neutrophil count of 92.2%.

Contrast-enhanced abdominal computed tomography (CT) was performed to evaluate the abdominal pain, which revealed the already identified desmoid tumor in the small bowel mesentery but no significant interval change in its size compared to that on the previous CT scan. However, a new 5 cm in size poorly-enhanced infiltrative mass lesion containing fluid and a small air density was detected at the mesenteric root (Fig. 1). An abscess combined with the desmoid tumor was suspected. Percutaneous drainage (PCD) of the new cystic mass lesion was performed. After PCD and antibiotic treatment, the cystic mass lesion shrank, but it continued to drain. The color of the leaking fluid was clear and yellowish, suggesting urine. No definite connection was observed between the ureter and the new mass lesion on CT, but a right ureterotumoral fistula was suspected based on the location of the mass. We suspected a right ureterotumoral fistula and an urinoma from urine leakage based on the CT findings and planned to surgically resect the mass and urinoma and repair the right ureter.

Tc-99m DTPA renal scintigraphy was performed preopera-

tively to assess the ureterotumoral fistula. Cut-off of the radioactivity was observed at bilateral mid-ureters during the excretion phase on dynamic renal scintigraphy images, suggesting bilateral ureterotumoral fistulas (Fig. 2). No radioactivity was observed in the cystic mass lesion because of PCD. On the other hand, radioactivity was found in the urine contained in the PCD tubes and the PCN tubes and urinary bladder, confirming the presence of an ureterotumoral fistula. F-18 fluorodeoxyglucose (FDG) positron emission tomography (PET)/CT was also performed to detect a hidden malignancy other than the desmoid tumor (Fig. 3). The PCD tube was locked just before the PET/CT scan and urine activity was seen instantly inside the cystic mass lesion. No abnormal increase in FDG uptake was detected to suggest a hidden malignancy, and the desmoid tumor lesion only showed a mildly increased FDG uptake.

As unexpected bilateral ureterotumoral fistulas were detected on renal scintigraphy, removal of the tumor could result in bilateral ureteral dysfunction. Therefore, the treatment plan was changed from surgical resection to conservative management with medication. The patient has been receiving regular clinical follow-up at our medical center.

DISCUSSION

Renal scintigraphy is a very sensitive and non-invasive modality for evaluating renal function and detecting urinary leakage (10). Our patient was clinically suspected to have an ureterotumoral fistula due to the desmoid tumor; however, contrast-en-

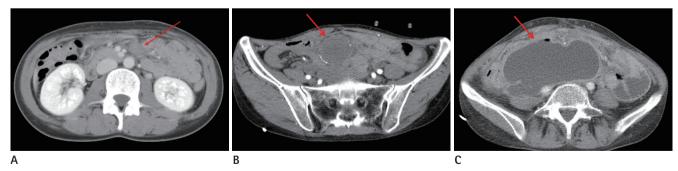

Fig. 1. A 35-year-old woman with Gardner syndrome.

A. Transaxial CT images of the patient. A histologically confirmed desmoid tumor is located in the small bowel mesentery on preoperative abdomen CT (arrow).

B. One year later, contrast-enhanced abdominal CT was performed to evaluate the abdominal pain. The already identified desmoid tumor (arrow) is noted in the small bowel mesentery.

C. A new poorly-enhanced cystic mass lesion with an air bubble (arrow) is found in the small bowel mesentery.

CT = computed tomography

hanced CT images did not reveal a definite connection between the ureter and the mesenteric mass lesion. As functional nuclear images can detect pathological lesions early before significant anatomical changes, we were able to diagnose the involvement of bilateral ureters by the tumor and change the treatment plan. However, although renal scintigraphy demonstrated bilateral ureterotumoral fistulas, the anatomical location of the fistulas was not clear. Renal scintigraphy using a gamma camera integrated with CT would be more helpful in this case. Hybrid single photon emission computed tomography/CT imaging provides both functional and anatomical information, which demonstrates the superior diagnostic value of functional-anatomical hybrid imaging (5, 6).

The optimal treatment for desmoid tumors is controversial and difficult to determine. Clinical follow-up with close observation is recommended for stable asymptomatic patients with a desmoid tumor (1). However, surgical removal is considered to be the first-line treatment for symptomatic patients, and com-

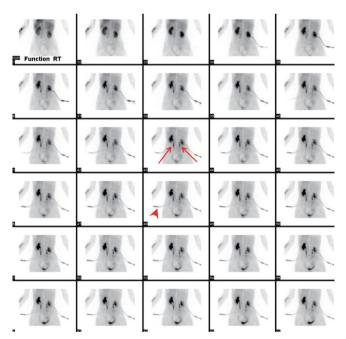

Fig. 2. Excretory phase of Tc-99m DTPA renal scintigraphy. Normal radiotracer uptake into the renal cortex and pelvis is seen with radiotracer uptake in the percutaneous nephrostomy tube in the first row. However, the radiotracer is persistently retained and is detected in bilateral renal pelvis and proximal ureters with a cut-off of radioactivity at bilateral mid-ureters (arrows). Only faint radiotracer activity is seen in bilateral distal ureters and increased radiotracer activity is seen in the percutaneous drainage (PCD) tube (arrowhead). The radiotracer did not accumulate in the cystic mass lesion because of the PCD tube. DTPA = diethylenetriamine pentaacetic acid

plete resection of the desmoid tumor with negative microscopic resection margins is the standard goal (1). However, many clinicians are reluctant to perform a surgical resection because of the high recurrence rate. Moreover, the surgical trauma could cause a recurrence by itself (7-9). Complete surgical resection of an in-

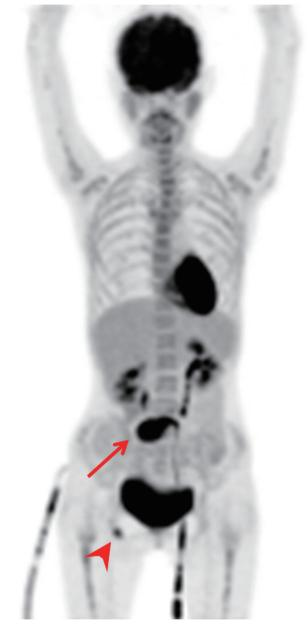

Fig. 3. Maximal intensity projection FDG PET/CT scan. PET/CT images were acquired after locking the percutaneous drainage tube. Similar to the renal scintigraphy images, radioactivity is retained in the urine from the renal pelvis to the mid-ureter level in both kidneys. Radioactivity is also detected in the urine in the cystic mass lesion (arrow). The focal FDG activity of the right pubic bone (arrowhead) indicates a traumatic change.

CT = computed tomography, FDG = fluorodeoxyglucose, PET = positron emission tomography

tra-abdominal desmoid tumor is extremely difficult and it may be impossible in some cases (1, 7). Because incomplete surgical removal produces a high risk of recurrence and a second operation for treating a recurrent tumor is very difficult to perform due to the intra-abdominal adhesions caused by the previous operation, the surgical approach for an intra-abdominal desmoid tumor should be considered cautiously (2). In addition, patients with familial adenomatous polyposis-associated desmoid tumors have an even higher risk of recurrence (1). Our patient was diagnosed with Gardner syndrome and had had a refractory desmoid tumor with right hydronephrosis. Because of the new symptoms and urine leakage, complete surgical removal of the desmoid tumor and urinoma with repair of the right ureter was preferentially considered, in spite of the deteriorated right ureter function. However, because Tc-99m DTPA renal scintigraphy demonstrated bilateral ureterotumoral fistulas, conservative management was selected to avoid complications that may occur after surgical resection.

We report a case of a patient with an intra-abdominal desmoid tumor who showed unexpected bilateral ureterotumoral fistulas on Tc-99m DTPA renal scintigraphy. Tc-99m DTPA renal scintigraphy was helpful to confirm the diagnosis of an ureterotumoral fistula and to decide the treatment plan.

REFERENCES

1. Escobar C, Munker R, Thomas JO, Li BD, Burton GV. Update on desmoid tumors. *Ann Oncol* 2012;23:562–569

- 2. Lath C, Khanna PC, Gadewar SB, Agrawal D. Inoperable aggressive mesenteric fibromatosis with ureteric fistula. Case report and literature review. *Eur J Radiol* 2006;59: 117-121
- Kim DU, McQuinn G, Lin E, Lee M. Renographic demonstration of desmoid tumor-ureteral fistula. *Clin Nucl Med* 2016;41:44-45
- Richard HM 3rd, Thall EH, Mitty H, Gribetz ME, Gelernt I. Desmoid tumor-ureteral fistula in Gardner's syndrome. Urology 1997;49:135-138
- Jung RS, Agarwal K, Sood A, Bhattacharya A, Mittal BR. Hybrid SPECT/CT as a diagnostic modality in suspected urinoma with ambiguous planar Tc99m EC renal scintigraphy. *Indian J Nucl Med* 2013;28:254–255
- Poyraz NY, Ozdemir E, Keskin M, Türkölmez S. Additional value of SPECT/CT to Tc-99m MAG3 renal scintigraphy in the diagnosis of a patient with ureteroileal fistula. *Mol Imaging Radionucl Ther* 2012;21:84–87
- Jones IT, Jagelman DG, Fazio VW, Lavery IC, Weakley FL, McGannon E. Desmoid tumors in familial polyposis coli. *Ann Surg* 1986;204:94-97
- Sportiello DJ, Hoogerland DL. A recurrent pelvic desmoid tumor successfully treated with tamoxifen. *Cancer* 1991; 67:1443-1446
- 9. Kabra V, Chaturvedi P, Pathak KA, deSouza LJ. Mesenteric fibromatosis: a report of three cases and literature review. *Indian J Cancer* 2001;38:133-136

신장 신티그래피에서 발견된 요관-종양 샛길을 동반한 데스모이드 종양 1예

유현우¹ · 이규택² · 이상미^{3*}

데스모이드 종양은 드문 양성 종양으로 침습적인 섬유모세포성 증식을 한다. 데스모이드 종양은 전이되지는 않지만, 국소 적으로 침윤하는 특성을 보이며 요관-종양 샛길을 형성할 수 있다. 저자들은 1년 전 복부 내 데스모이드 종양으로 진단되 었던 가드너 증후군의 과거력이 있는 35세 여자 환자에서 컴퓨터단층촬영 후 새롭게 낭성 종괴가 발견된 증례를 보고하고 자 한다. 낭성 종괴는 임상적으로 데스모이드 종양에 의한 우측 요관-종양 샛길로 형성된 요낭종으로 진단되었고, 수술적 절제를 계획하였다. 하지만 Tc-99m diethylenetriamin pentaacetic acid 신장 신티그래피를 통하여 양측 요관-종양 샛길을 발견하였고, 치료 계획을 보존적 치료로 수정하였다.

순천향대학교 천안병원 '영상의학과, 2'내과, 3핵의학과