



Intertrochanteric fracture with low-energy trauma in a young woman with anorexia nervosa

A case report

Jong Seok Park, MD^a, Hong Seop Lee, MD^b, Sung Hun Won, MD^c, Dhong Won Lee, MD^d, Ki Jin Jung, MD^a, Chang Hyun Kim, MD^a, Ja Hyung Kim, MD^c, Won Seok Lee, MD^c, Aeli Ryu, MD^e, Woo Jong Kim, MD^{a,*}

Abstract

Rationale: Anorexia nervosa is a chronic psychiatric disease defined by severe weight loss, due to fear of obesity, and self-imposed semi-starvation. Of the many complications following anorexia nervosa, low bone mineral density (BMD) is a significant risk factor for fractures. Anorexia nervosa is associated with higher risk of incident fracture in females across all age groups, and in males >40 years old. Sites at highest risk of fracture include the hip/femur and pelvis in females, and vertebrae in males with anorexia nervosa.

Patient concerns: A 29-year-old woman known to have suffered from anorexia nervosa 15 years ago visited the emergency department due to right hip pain after falling while getting out of a taxi. During the period of anorexia nervosa, she had a body mass index (BMI) of 14.06 kg/m² (weight, 36 kg; height, 1.60 m) and suffered from amenorrhea. At the time of presentation, she had a BMI of 19.53 kg/m² (weight, 50 kg; height, 1.60 m) and had regular menstrual periods, indicating clinical recovery from anorexia nervosa.

Diagnoses: Plain radiography, computed tomography, and bone scintigraphy revealed AO 31-A2.2 type right hip proximal femur intertrochanteric fracture. The BMD showed a T score of -3.9 in the hip and -3.6 at the lumbar level, indicating severe osteoporosis.

Interventions: Osteosynthesis was performed with proximal femoral nail antirotation (PFNA) and wiring.

Outcomes: There were no specific symptoms, such as trauma or infection, during postoperative rehabilitation and postoperative management, and she was discharged after 2 weeks. After 1 year of follow-up at our outpatient clinic, she had no complications.

Lessons: Here, we describe an unusual case of unilateral femoral intertrochanteric fracture that occurred after clinical recovery from anorexia nervosa. This case indicated that the risk of fracture remains even after recovery of BMI. We propose that women who have clinically recovered from anorexia nervosa should be advised to undergo annual osteodensitometric analyses after consulting with specialists in other areas (psychiatry, endocrinology, eating disorders).

Abbreviations: BMD = bone mineral density, BMI = body mass index, MAT = marrow adipose tissue, PFNA = proximal femoral nail antirotation.

Keywords: anorexia nervosa, femoral intertrochanteric fracture, osteoporosis

Editor: N/A.

JSP and HSL contributed equally to this study and should be considered co-first authors.

No benefits in any form have been received or will be received from a commercial party related directly or indirectly to the subject of this article

The authors have no potential conflicts of interest to disclose.

^a Department of Orthopaedic Surgery, Soonchunhyang University Hospital Cheonan, 31, Suncheonhyang 6-gil, Dongam-gu, Cheonan, ^b Department of Foot and Ankle Surgery, Nowon Eulji Medical Center, Eulji University, 68, Hangeulbiseok-ro, Nowon-gu, ^c Department of Orthopaedic Surgery, Soonchunhyang University Hospital Seoul, 59, Daesagwan-ro, Yongsan-gu, ^d Department of Orthopaedic Surgery, Konkuk University Medical Center, 120-1, Neungdong-ro, Gwangjin-gu, Seoul, ^e Department of Obstetrics and Gynecology, Soonchunhyang University Hospital Cheonan, 31, Suncheonhyang 6-gil, Dongam-gu, Cheonan, Korea.

* Correspondence: Woo Jong Kim, Department of Orthopaedic Surgery, Soonchunhyang University Hospital Cheonan, 31, Suncheonhyang 6-gil, Dongam-gu, Cheonan 31151, Korea (e-mail: kwj9383@hanmail.net).

Copyright © 2019 the Author(s). Published by Wolters Kluwer Health, Inc. This is an open access article distributed under the terms of the Creative Commons Attribution-Non Commercial License 4.0 (CCBY-NC), where it is permissible to download, share, remix, transform, and buildup the work provided it is properly cited. The work cannot be used commercially without permission from the journal.

Medicine (2019) 98:29(e16499)

Received: 25 January 2019 / Received in final form: 17 May 2019 / Accepted: 25 June 2019

http://dx.doi.org/10.1097/MD.000000000016499

1. Introduction

Anorexia nervosa is a chronic psychiatric disease associated with severe weight loss, due to fear of obesity, and self-imposed semistarvation. The definition of anorexia nervosa, as specified in the Diagnostic and Statistical Manual of Mental Disorders, Fifth Edition, includes body mass index (BMI) <18 kg/m², an intense fear of gaining weight or becoming overweight, disturbance in perception of one's own body weight or shape, an undue influence of body weight or shape on self-evaluation, and/or persistent lack of recognition of the seriousness of the current low body weight. Many deleterious consequences of anorexia nervosa can be reversed by weight restoration and resumption of normal eating behaviors. However, certain complications, such as low bone mineral density (BMD), can persist for decades after disease resolution [3,4] and cause lifelong debilitation.

Low BMD may confer a significant risk of fractures.^[5] An estimated 50% of women with anorexia nervosa, occurring at both trabecular and cortical sites, have BMD values more than 1 standard deviation (SD) below the mean of a population of young, healthy women, and an additional 35% have bone density values more than 2.5 SD below the mean.^[6] Vestergaard et al^[4] noted that a higher risk of hip fracture in sufferers of anorexia nervosa, including females across all age groups and males >40 years old. The mechanism underlying the change in

bone homeostasis is known to be related to modification of body composition and hormonal changes. With regard to body composition changes, despite low peripheral and visceral fat stores, bone marrow adipose tissue (MAT) inversely increases in anorexia nervosa. Previous studies have demonstrated the clinical significance of elevated levels of MAT, and its relationship to bone density and bone strength. In terms of hormonal changes, hypothalamic amenorrhea is a frequent symptom in females with anorexia nervosa. Hypothalamic amenorrhea results in low androgen levels, in addition to a low estrogen level, which is critical for preserving bone density. Therefore, bone resorption is decreased by the osteoclastic inhibition produced by estrogen. The sites at highest fracture risk include the hip/femur and pelvis in females, and vertebrae in males with anorexia nervosa.

Bardone-Cone et al proposed a definition of clinical recovery from anorexia nervosa in women as a BMI of at least 18.5, with no binge eating, purging, or fasting in the prior 3 months. [10] Weight gain and menstrual recovery are associated with stabilization of BMD. However, complete recovery does not occur, and residual deficits often persist. [11] Therefore, it is obvious that the risk of fracture persists even after clinical recovery from anorexia nervosa.

Here, we report a patient who presented with unilateral femoral intertrochanteric fracture following recovery from anorexia nervosa, with a normal BMI and regular menstrual period.

2. Case description

This case report was approved by the Institutional Review Board of Soonchunhyang University Hospital (IRB No. 2019-02-013). The patient gave written informed consent for publication of this report and the accompanying images.

A 29-year-old woman visited our emergency department due to pain in the right hip after falling while getting out of a taxi. She was known to have suffered from anorexia nervosa with amenorrhea 15 years earlier and had recovered 13 years before presentation. During the period of anorexia nervosa, her weight and height were 36 kg and 1.60 m, respectively, with a BMI of 14.06 kg/m². At that time, she had ingested nothing but water every day for the first 6 months and her weight had decreased from 53 to 36 kg. In addition, she experienced amenorrhea. For the next 18 months, she ate only once a week and experienced irregular menstruation. After this time, she began eating regularly and gained weight gradually. At the time of presentation, she weighed 50 kg with a BMI of 19.53 kg/m², and had regular menstrual periods; this confirmed clinical recovery from anorexia nervosa. The patient had a smoking history of 10 pack-years and consumed alcohol three times per week. Plain radiographs revealed AO 31-A2.2 type right hip proximal femur intertrochanteric fracture (Fig. 1), and computed tomography confirmed intertrochanteric fracture, as seen on plain radiographs (Fig. 2). Bone scintigraphy revealed increased uptake in the right femoral intertrochanteric region suggesting fractures, and there were no other specific findings (Fig. 3). The serum calcium level was 9.1 mg/dL (normal range: 8.0-10.5 mg/dL) and the serum phosphorus level was 3.2 mg/dL (normal range: 2.5-5.5 mg/dL). At the time of presentation, dual-energy X-ray absorptiometry (DXA) was performed. Based on the patient's age, the T score was -3.9in the hip and -3.6 at the lumbar level, corresponding to severe osteoporosis. [12,13] Endocrinological studies, including follicle stimulating hormone (FSH), luteinizing hormone (LH), thyroid stimulating hormone (TSH), adrenocorticotrophic hormone (ACTH), and growth hormone (GH), were performed but there were no abnormal findings. At 6 days after the injury, osteosynthesis was performed with proximal femoral nail antirotation (PFNA; Synthes, Paoli, Switzerland) and wiring (Fig. 4). Six

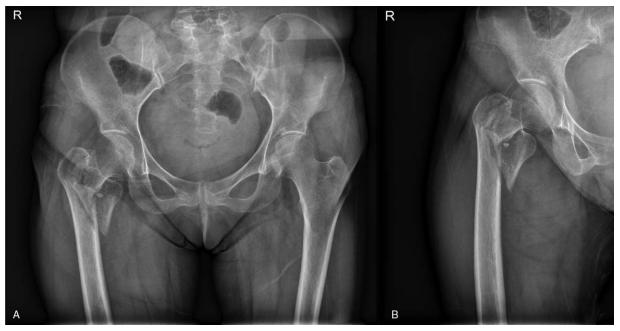

Figure 1. Radiographs of the right hip demonstrating femoral intertrochanteric fracture.

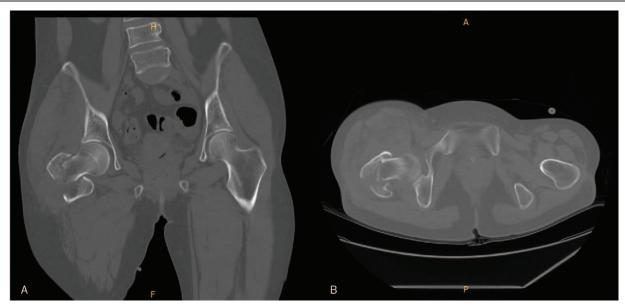

Figure 2. Computed tomography of the hip demonstrating femoral intertrochanteric fracture.

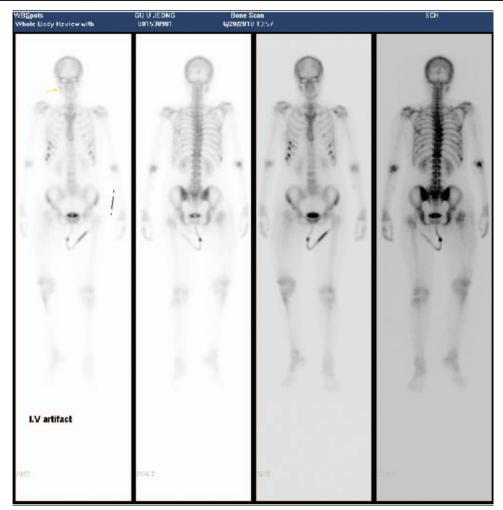

Figure 3. Bone scintigraphy showing mild increased uptake in the right femoral intertrochanteric region.

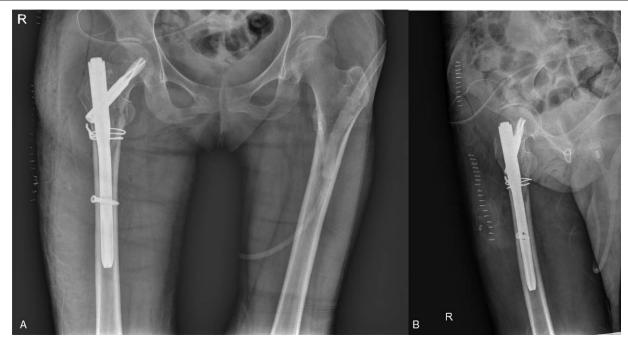

Figure 4. Postoperative anteroposterior and lateral radiographs of the right hip showing osteosynthesis with proximal femoral nail antirotation (PFNA) and wiring.

weeks later, the patient returned to everyday life and reported mild pain at the operation site. Plain radiography at the 6-month follow-up showed complete union of the intertrochanteric fracture (Fig. 5), and gradual advancement to full activity was achieved. She had no complications or recurrence of symptoms at the 1-year follow-up. However, on DXA scan, the T score showed values of -3.4 in the hip and -4.2 at the lumbar level, indicating that she had not fully recovered from osteoporosis.

3. Discussion

To our knowledge, this is the first report of a case of femoral intertrochanteric fracture in a young woman following recovery from anorexia nervosa. At the time of presentation, our patient's BMI had returned to normal $(19.53\,\mathrm{kg/m^2})$ and she also had menstrual periods. However, analysis of BMD at the time of presentation showed T scores of -3.0 in the hip and -3.6 at the lumbar level, indicating that the patient still had osteoporosis

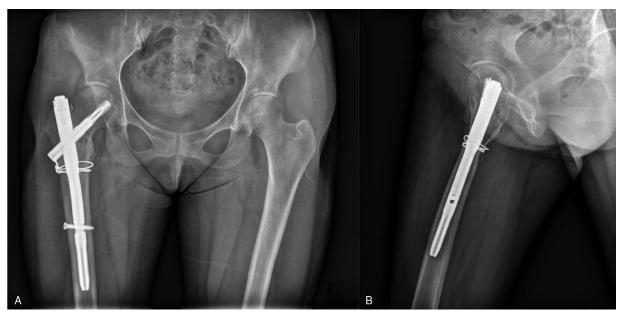

Figure 5. Six-month follow-up images showing complete union of the fracture site and absence of specific complications, such as nonunion and malunion.

despite clinical recovery from anorexia nervosa. The risk of femoral fracture increases exponentially with age, corresponding with the fact that age is one of the risk factors of hip fracture. [14] However, fractures at the hip are generally considered related to osteoporosis, so a risk of fracture may exist in young patients with low BMD. [15] The decrease in BMD associated with anorexia nervosa involves both trabecular and cortical bone, with the microarchitecture characterized by increased cortical porosity and decreased trabecular thickness. [16] The increased fracture risk after diagnosis suggests that the anorectic state does permanent damage to the skeleton, which may be later exacerbated by the age-related decline in BMD. The first possibility was supported by Herzog et al,[17] who reported reduced BMD even many years after the onset of anorexia nervosa. On the other hand, the anorectic state may not have been successfully reversed, leading to a decrease in bone mass and thus biomechanical competence. This possibility was underlined by studies indicating that BMD recovery was related to disease outcome^[17] and a high relapse rate.^[18] The low BMD and increased fracture risk at this early stage of life may have longterm consequences.

To improve bone density, the best strategy includes maintaining normal weight and menstrual function. However, complete restoration of bone density to a normal level does not usually occur. Therefore, all patients who have clinically recovered from anorexia nervosa should undergo regular measurement of BMD with DXA. If the BMD does not return to normal after clinical recovery from anorexia nervosa, other therapeutic options to treat low bone density should be discussed. According to the general guidelines, treatment options for low bone density include calcium and vitamin D consumption, hormonal replacement, and pharmacological therapies (denosumab, teriparatide, and/or bisphosphonates).^[11] We recommended the above medications to the patient, but she refused due to cost concerns and took only calcium.

Weight-bearing exercises and physical activity are generally recommended in noneating disorder patients with low BMD. [19,20] Mechanical loading has osteogenic properties, positively affects the bone geometry, and leads to increased bone mineral accrual in young patients. [21] Physical activity can also reduce the risk of falls, which in turn decreases the risk of fragility fractures. [22] However, in patients with anorexia nervosa, recommendations are limited and study results vary based on the severity of illness and type of mechanical loading. [23]

Rigotti et al^[24] reported an approximately seven times higher risk of fractures in women with anorexia nervosa compared to an age-matched control population. Vestergaard et al^[4] reported that an increased risk of fractures persists for many years after diagnosis of anorexia nervosa, indicating permanent skeletal damage. According to the literature and the present case report, women with anorexia nervosa should recognize that they are at high risk of fractures and should take additional care in everyday life.

4. Conclusion

We described an unusual case of unilateral femoral intertrochanteric fracture that occurred after clinical recovery from anorexia nervosa. This case showed that the risk of fracture remains even after recovery of BMI after anorexia nervosa. We propose that, after consulting with specialists in other fields (psychiatry, endocrinology, eating disorders), women who have clinically

recovered from anorexia nervosa should be advised to undergo annual osteodensitometric analyses and routine pharmacological therapies, to increase or maintain bone density level and thus minimize the risk of hip fracture.

Acknowledgments

The authors would like to thank the Soonchunhyang University Research Fund for support.

Author contributions

Conceptualization: Jong Seok Park, Aeli Ryu.

Investigation: Hong Seop Lee, Ki Jin Jung, Won Seok Lee.

Software: Chang Hyun Kim. Supervision: Sung Hun Won.

Visualization: Dhong Won Lee, Won Seok Lee.

Writing - original draft: Ja Hyung Kim, Woo Jong Kim.

Writing – review & editing: Woo Jong Kim. Woo Jong Kim: 0000-0002-4579-1008.

References

- Hofman M, Landewé-Cleuren S, Wojciechowski F, et al. Prevalence and clinical determinants of low bone mineral density in anorexia nervosa. Eur J Intern Med 2009;20:80–4.
- [2] American Psychiatric AssociationDiagnostic and statistical manual of mental disorders: DSM-5. 5th ed.2013; American Psychiatric Association, Washington, DC,
- [3] Lucas AR, Melton LJ, Crowson CS, et al. Long-term fracture risk among women with anorexia nervosa: a population-based cohort study. Mayo Clin Proc 1999;74:972–7.
- [4] Vestergaard P, Emborg C, Støving RK, et al. Fractures in patients with anorexia nervosa, bulimia nervosa, and other eating disorders—a nationwide register study. Int J Eat Disord 2002;32:301–8.
- [5] Marshall D, Johnell O, Wedel H. Meta-analysis of how well measures of bone mineral density predict occurrence of osteoporotic fractures. BMJ 1996;312:1254–9.
- [6] Miller KK, Grinspoon SK, Ciampa J, et al. Medical findings in outpatients with anorexia nervosa. Arch Intern Med 2005;165:561–6.
- [7] Bredella MA, Fazeli PK, Miller KK, et al. Increased bone marrow fat in anorexia nervosa. J Clin Endocrinol Metab 2009;94:2129–36.
- [8] Schorr M. The endocrine manifestations of anorexia nervosa: mechanisms and management. Nat Rev Endocrinol 2017;13:174–86.
- [9] Nagata JM, Golden NH, Leonard MB, et al. Assessment of sex differences in fracture risk among patients with anorexia nervosa: a population-based cohort study using the health improvement network. J Bone Miner Res 2017;32:1082–9.
- [10] Bardone-Cone AM, Harney MB, Maldonado CR, et al. Defining recovery from an eating disorder: conceptualization, validation, and examination of psychosocial functioning and psychiatric comorbidity. Behav Res Ther 2010;48:194–202.
- [11] Misra M, Klibanski A. Anorexia nervosa and its associated endocrinopathy in young people. Horm Res Paediatr 2016;85:147–57.
- [12] Barbieri RL. Bone loss in young women. OBG Manag 2006;18:51-61.
- [13] Ferrari S, Bianchi ML, Eisman JA, et al. Osteoporosis in young adults: pathophysiology, diagnosis, and management. Osteoporos Int 2012;23:2735–48.
- [14] Samelson EJ, Zhang Y, Kiel DP, et al. Effect of birth cohort on risk of hip fracture: age-specific incidence rates in the Framingham Study. Am J Public Health 2002;92:858–62.
- [15] Warriner AH, Patkar NM, Curtis JR, et al. Which fractures are most attributable to osteoporosis? J Clin Epidemiol 2011;64:46–53.
- [16] Zuckerman-Levin N, Hochberg Z, Latzer Y. Bone health in eating disorders. Obes Rev 2014;15:215–23.
- [17] Herzog W, Minne H, Deter C, et al. Outcome of bone mineral density in anorexia nervosa patients 11.7 years after first admission. J Bone Miner Res 1993;8:597–605.
- [18] Isager T, Brinch M, Kreiner S, et al. Death and relapse in anorexia nervosa: Survival analysis of 151 cases. J Psychiatr Res 1985;19:515–21.

- [19] Gregg EW, Cauley JA, Seeley DG, et al. Physical activity and osteoporotic fracture risk in older women. Study of Osteoporotic Fractures Research Group. Ann Intern Med 1998;129:81–8.
- [20] Feskanich D, Willett W, Colditz G. Walking and leisure-time activity and risk of hip fracture in postmenopausal women. JAMA 2002;288:2300–6.
- [21] Dowthwaite JN, Rosenbaum PF, Scerpella TA. Site-specific advantages in skeletal geometry and strength at the proximal femur and forearm in young female gymnasts. Bone 2012;50:1173–83.
- [22] Giangregorio L, El-Kotob R. Exercise, muscle, and the applied load-bone strength balance. Osteoporos Int 2017;28:21–33.
- [23] Waugh EJ, Woodside DB, Beaton DE, et al. Effects of exercise on bone mass in young women with anorexia nervosa. Med Sci Sports Exerc 2011;43:755–63.
- [24] Rigotti NA, Neer RM, Skates SJ, et al. The clinical course of osteoporosis in anorexia nervosa: a longitudinal study of cortical bone mass. JAMA 1991;265:1133–8.