

IMAGES IN CLINICAL RADIOLOGY

Typical CT and MRI Features of Pancreatic Acinar Cell Carcinoma

Main teaching point: Typical imaging features of pancreatic acinar cell carcinoma are relatively large, with a well-defined margin, exophytic growth, and heterogeneous enhancement

Kyoung A. Baek, Seung Soo Kim and Hyoung Nam Lee

Keywords: pancreatic neoplasms; acinar cell carcinoma; computed tomography; magnetic resonance imaging

Case History

A 73-year-old man was admitted for evaluation of a pancreatic mass that was incidentally detected at a local clinic. He had a history of a 5 kg weight loss over a onemonth period. The serum lipase was slightly elevated (103 IU/L), but amylase and tumor markers were within the normal range as follows: amylase, 79 IU/L; carbohydrate antigen (CA 19-9), 2.71 U/ml; and carcinoembryonic antigen (CEA), 1.75 ng/ml. Contrast-enhanced computed tomography (CT) (Figure 1) demonstrated a 12 cm, heterogeneous enhancing mass (arrow) in the pancreatic body and tail. Magnetic resonance imaging (MRI) (Figure 2) showed hemorrhage (arrowhead) and necrosis (open arrowhead) within the mass (arrow). The mass (arrow) revealed delayed enhancement on a dynamic gadolinium-enhanced image, and the pancreatic ductal dilatation (open arrow) was not severe compared with the mass size. On diffusion-weighted imaging (b = 800 s/mm^2) and apparent diffusion coefficient map (**Figure 3**), the mass (arrow) showed diffusion restriction. The patient underwent distal pancreatectomy and was diagnosed with acinar cell carcinoma (ACC).

Comment

ACC is a rare neoplasm of the pancreas (<1% of pancreatic neoplasms). ACC usually occurs in the fifth to seventh decades of life and arises in male patients more than in female patients [1]. This pancreatic tumor produces lipase, which occasionally causes polyarthritis and fat necrosis. Surgical resection is the treatment of choice for ACC. Although ACC is a malignant neoplasm, its prognosis is better than that of pancreas ductal adenocarcinoma (PDAC) [1].

Regarding their appearance on imaging, both ACCs and PDACs show hypovascularity compared with the pancreas parenchyma, but ACCs have the following characteristic features that are helpful in differentiating them from PDACs: relatively larger size (average,

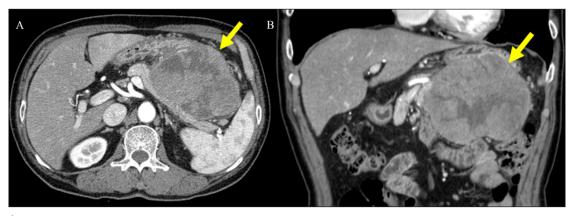

Figure 1.

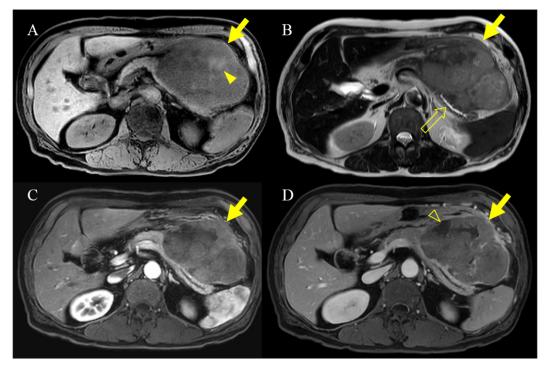

Figure 2.

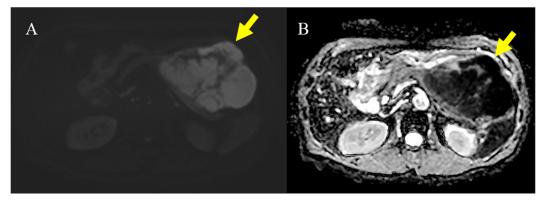

Figure 3.

6 cm), exophytic growth, a well-defined margin with enhanced capsule, lack of or relatively mild pancreatic duct dilatation or vascular encasement, internal necrosis, and cystic changes [1]. Solid pseudopapillary tumor (SPT) can show similar imaging findings to ACC, but SPT usually occurs in young women, in whom ACC rarely develops [1].

Funding Information

This research did not receive any specific grant from funding agencies in the public, commercial or not-for-profit sectors.

This work was supported by the Soonchunhyang University Research Fund.

Competing Interests

The authors have no competing interests to declare.

Reference

1. **Tatli, S, Mortele, KJ** and **Levy, AD,** et al. CT and MRI features of pure acinar cell carcinoma of the pancreas in adults. *AJR American Journal of Roent-genology.* 2005; 184(2): 511–9. DOI: https://doi.org/10.2214/ajr.184.2.01840511

How to cite this article: Baek, KA, Kim, SS and Lee, HN. Typical CT and MRI Features of Pancreatic Acinar Cell Carcinoma. *Journal of the Belgian Society of Radiology.* 2019; 103(1): 43, 1–3. DOI: https://doi.org/10.5334/jbsr.1854

Submitted: 28 May 2019 Accepted: 30 May 2019 Published: 28 June 2019

]u[

Copyright: © 2019 The Author(s). This is an open-access article distributed under the terms of the Creative Commons Attribution 4.0 International License (CC-BY 4.0), which permits unrestricted use, distribution, and reproduction in any medium, provided the original author and source are credited. See http://creativecommons.org/licenses/by/4.0/.

 $\it Journal$ of the Belgian Society of Radiology is a peer-reviewed open access journal published by Ubiquity Press.

OPEN ACCESS &